

## Contrast enhanced ultrasound (CEUS) in primary liver cancer

Case studies courtesy of

Dirk-André Clevert, MD

Professor of Radiology Interdisciplinary Ultrasound-Center, Department of Clinical Radiology University of Munich-Grosshadern Campus, Germany

Lesion	>	Arterial Phase >	Portal Venous Phase >	Late Phase	>
HCC Hepatocellular carcinoma	Typical features	Hyperenhancing, complete Nonenhancing areas (if large)	Isoenhancing	Hypoenhancing (slightly or moderately) Isoenhancing	
	Additional features	Basket pattern, chaotic vessels Enhancing tumor thrombus Hypo/ nonenhancing	Nonenhancing regions	Nonenhancing	
CCC Cholangiocellular carcinoma	Typical features	Rim-like hyper-enhancement, central hypoenhancement	Hypoenhancing	Nonenhancing	
	Additional features	Nonenhancing regions, inhomogeneous hyperenhancement	Nonenhancing regions	Nonenhancing regions	

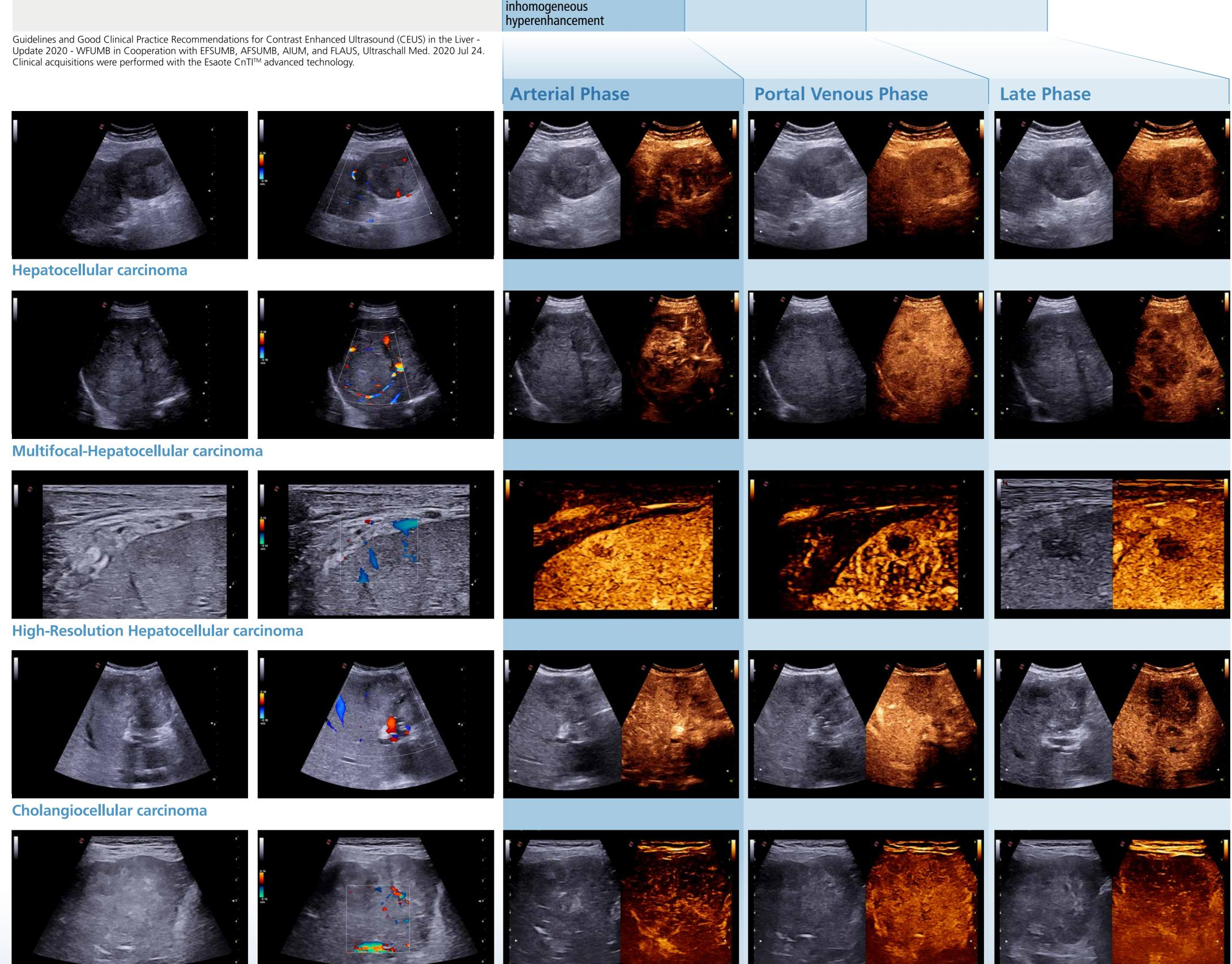

**High-Resolution Cholangiocellular carcinoma**