White Paper

Virtual Navigator Transperineal Urology





"Biparametric and multiparametric magnetic resonance fused in real-time with Ultrasound improves the accuracy by reducing time and number of biopsies"

Dr. Riccardo Galli, Clinica Castelli Urology Department, Bergamo (Italy)

Introduction

Prostate cancer is the most common tumor in male patients and the second/third cause of death by cancer in the United States and Europe.^{1,2,3,4}

The early and accurate diagnosis and localization of suspect cancer areas is of fundamental importance to providing more appropriate therapy management. The current diagnostic algorithm, based on rectal examinations, PSA testing, and ultrasound-guided prostate biopsies, provides limited information in this regard.⁴

Magnetic resonance imaging of the prostate

Magnetic resonance imaging of the prostate with T2-weighted sequences was first documented in the mid-1980s.⁵

T2-weighted sequences demonstrated relatively low sensitivity and specificity in the diagnosis of prostate cancer and moderate accuracy in locoregional staging.

Multiparametric nuclear magnetic resonance imaging (mpMRI) of the prostate, which includes morphological (T2-weighted) and functional (water diffusion and contrastographic) sequences, is currently the reference standard for the diagnosis, localization, and staging of suspicious prostate cancer.^{6,7,8,9}

The limitations of mpMRI include costs, the time required to carry out the examination, and the need to use a paramagnetic contrast medium (gadolinium). In addition, the potential risk of compromising the renal function and the accumulation of paramagnetic contrast within the central nervous system represent further limitations that are significant to the use of the paramagnetic contrast medium.¹⁰

Various studies recently demonstrated that the data provided by the contrastographic sequences is limited and that the added diagnostic value of the contrast medium is low.¹⁷

Biparametric magnetic resonance imaging (bpMRI), which includes T2– and diffusion-weighted sequences, was introduced in a bid to overcome these limitations.^{11,12,13,14,15,16,18}

The advantages of bpMRI include cost reductions, a decrease in the time required to carry out the examination, and the absence of gadolinium. In addition, bpMRI has generated results that correlate with mpMRI.^{14,15,19}

Fusion biopsy

Biparametric and multiparametric magnetic resonance makes it possible to identify high suspicious for prostate areas on which to focus "targeted" sampling (fusion biopsy) with the aim of improving the accuracy and rate of diagnosing high-risk prostate cancer by reducing the amount of time and number of biopsies required to obtain a diagnosis.^{20,21}

The aim of fusion biopsies is to maximize and accelerate the diagnosis of prostate cancer by reducing the need to resort to multiple sets of biopsies carried out "blind," increasing the diagnosis of aggressive tumors while reducing that of slow-growing tumors, and guiding urologists in selecting the type of management most suitable for the patients involved.

There are currently various image fusion systems. They are all based on the principle of overlaying MRI images with real-time ultrasounds, with the aim of guiding sampling to prostatic areas of concern using ultrasound guiding.

The first relevant difference is the type of access to the gland. Some systems use transrectal access, while others use transperineal access. In recent years, the latter has been widely reevaluated, both as regards its superiority in sampling the apex and front section of the gland and its significantly lower risk of lesions to the prostatic venous plexus.

In addition, the inevitable movement of the convex probe used for transrectal access alters the capsular profile, particularly in apical sampling, thereby decreasing the accuracy of the fusion.²²

Lastly, the recent significant increase of infectious complications following prostatic biopsies carried out transrectally (from 1% in 1996 to 4.1% in 2005, with associated episodes of sepsis at 72%) is increasingly bringing into question the use of this type of access. With the transperineal approach, the rate of hospitalization for post-procedure infectious complications is negligible.^{23,24,25}

Another difference involves the use of a transperineal template. The potential advantage of using a transperineal template is the provision of spatial coordinates with which every biopsy can potentially be repeated, and applications in the event of active surveillance or indication to focal therapy. The main disadvantage, however, is the need to have multiple access to the perineum. The examination must therefore be carried out in an surgery room and under spinal/general anesthetic. Conversely, the absence of a template makes access to the gland possible via a



"Fusion Imaging approach has prevented some 30% of patients subjected to the examination from undergoing unnecessary biopsies"

Dr. Eugenio Martorana, Clinica Castelli Urology Department, Bergamo (Italy)

single entry point in the perineum through which a potentially unlimited number of biopsies can be carried out with a significant reduction in pain and lesions in the surrounding organs (venous plexus, nerve fascicles).²⁴

These advantages mean that the examination can be carried out as a outpatient procedure under simple local anesthetic.

Despite these differences, studies have yet to conclusively prove the superiority of one system over the other.

Fusion-guided prostate biopsy with transperineal access and without the aid of a template: the technique

With the aid of an Esaote TRT33 Bi-Plane endocavity probe, local anesthetic is applied (4 cc Mepivacaine 2% via 21 G needle) with access on the median raphe approximately 1.5 cm from the anal orifice.

The anesthetic is injected behind the apex of the prostate and extended in a "horseshoe" shape around the side of the apex itself.

The virtual navigator system then proceeds with the fusion of US-MRI images with continuous real-time control of the correct overlap of images.

Real-time fusion is achieved through continuous communication between the ultrasound probe equipped with a tracking device and a magnet, which is placed on the patient's abdomen and verifies in real time the spatial coordinates of the biopsy needle and the virtual targets (suspect areas) to be biopsied.

An 18 G 200 mm biopsy needle is introduced into the access point in the anaesthetized area and, with the aid of navigation, reaches the virtual targets planned for MRI using axial ultrasound scanning. In prostates of a volume >60 g, it is possible to make two access points, at approximately 1 cm to the side of the median raphe, to prevent the path of the needle from being too centrifugal in comparison to the access point. By convention, the virtual target is positioned in the most apical portion of the suspect lesion to ensure that the needle carriage can advance into the area to be biopsied. This is possible only with the transperineal approach, in which the needle always advances with the same orientation in the apical-basal direction.

This method of sampling the gland helps the anatomical pathologist in the spatial reconstruction of the biopsied lesion. In ad-

dition, the inevitable movement of the convex probe used for transrectal access alters the capsular profile, particularly in apical sampling, thereby decreasing the accuracy of the fusion.

Results

The results gathered thus far reflect the literature data, with a diagnostic rate for neoplasms generally higher than 50%. This rate is significantly higher if we consider diagnoses involving highly suspect lesions, for which the detection rate ranges from 70% to over 90% for lesions with PI-RADS scores of 4 and 5 respectively. Furthermore, in our experience, MRI of the prostate has avoid some 30% of patients subjected to the examination from undergoing "unnecessary biopsies.

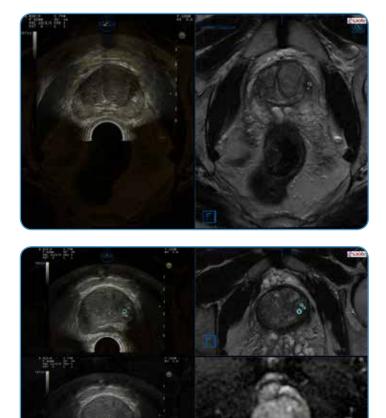

References

- Siegel R, Naishadham D, Jemal A. Cancer statistics, 2013. CA Cancer J Clin 2013;63(1):11-30
- [2] Jemal A, Center MM, DeSantis C, Ward EM. Global patterns of cancer incidence and mortality rates and trends. Cancer Epidemiol Biomarkers Prev 2010;19(8):1893-907
- [3] Ferlay J, Autier P, Boniol M, Heanue M, Colombet M, Boyle P. Estimates of the cancer incidence and mortality in Europe in 2006. Ann Oncol 2007;18(3):581-92
- [4] Fine SW, Amin MB, Berney DM, et al. A contemporary update on pathology reporting for prostate cancer: biopsy and radical prostatectomy specimens. Eur Urol 2012;62(1):20-39
- [5] Poon PY, McCallum RW, Henkelman MM, et al. Magnetic resonance imaging of the prostate. Radiology. 1985;154(1):143–149
- [6] Rais-Bahrami S, Siddiqui MM, Turkbey B, et al. Utility of multiparametric magnetic resonance imaging suspicion levels for detecting prostate cancer. J Urol 2013; 190(5): 1721–28
- [7] Siddiqui MM, Rais-Bahrami S, Truong H, et al. Magnetic resonance imaging/ultrasound-fusion biopsy significantly upgrades prostate cancer versus systematic 12-core transrectal ultrasound biopsy. Eur Urol 2013; 64(5):713-19
- [8] Bloch BN, Genega EM, Costa DN, et al. Prediction of prostate cancer extracapsular extension with high spatial resolution dynamic contrast-enhanced 3-T MRI. Eur Radiol 2012;22(10):2201–10
- [9] de Rooij M, Hamoen EH, Fütterer JJ, Barentsz JO, Rovers MM. Accuracy of multiparametric MRI for prostate cancer detection: a meta-analysis. AJR Am J Roentgenol 2014;202(2):343-51
- [10] Olchowy C, Cebulski K, Łasecki M, Chaber R, Olchowy A, Kałwak K, Zaleska-Dorobisz U. The presence of the gadolinium-based contrast agent depositions in the brain and symptoms of gadolinium neurotoxicity - A systematic review. PLoS One. 2017 10;12(2)
- [11] Fascelli M, Rais-Bahrami S, Sankineni S, et al. Combined biparametric prostate magnetic resonance imaging and prostate-specific antigen in the detection of prostate cancer: a validation study in a biopsy-naive patient population. Urology 2016; 88:125-134
- [12] Scialpi M, Martorana E, D'Andrea A. Standardizing biparametric MRI to simplify and improve Prostate Imaging Reporting and Data System, version 2, in prostate cancer management. AJR Am J Roentgenol. 2016;6:W1-2
- [13] Rais-Bahrami S, Siddiqui MM, Vourganti S, et al. Diagnostic value of biparametric magnetic resonance imaging (MRI) as an adjunct to prostate-specific antigen (PSA)-based detection of prostate cancer in men without prior biopsies. BJU Int 2015(3);115:381-8
- [14] Scialpi M, Prosperi E, D'Andrea A, et al. Biparametric versus Multiparametric MRI with Non-endorectal Coil at 3T in the Detection and Localization of Prostate Cancer. Anticancer Res. 2017;37(3):1263-1271

- [15] Baco E, Ukimura O, Rud E, et al. Magnetic resonance imaging-transectal ultrasound image-fusion biopsies accurately characterize the index tumor: correlation with step-sectioned radical prostatectomy specimens in 135 patients. Eur Urol 2015;67(4):787–794
- [16] Radtke JP, Schwab C, Wolf MB, et al. Multiparametric magnetic resonance imaging (MRI) and MRI-transrectal ultrasound fusion biopsy for index tumor detection: correlation Eur Urol. 2016;70(5):846-853
- [17] De Visschere P, Lumen N, Ost P, Decaestecker K, Pattyn E, Villeirs G. Dynamic contrast-enhanced imaging has limited added value over T2-weighted imaging and diffusion-weighted imaging when using PI-RADSv2 for diagnosis of clinically significant prostate cancer in patients with elevated PSA. Clinical Radiology 2017 72(1);23-32
- [18] Hricak H. Imaging prostate cancer. J Urol 1999; 162: 1329–1330
- [19] Radtke JP, Boxler S, Kuru TH, et al. Improved detection of anterior fibromuscular stroma and transition zone prostate cancer using biparametric and multiparametric MRI with MRI-targeted biopsy and MRI-US fusion guidance. Prostate Cancer and Prostatic Diseases 2015;18(3):288-296
- [20] Valerio M, et al. Detection of Clinically Significant Prostate Cancer Using Magnetic Resonance Imaging-Ultrasound Fusion Targeted Biopsy: A Systematic Review. EurUrol. 2015 Jul;68(1):8-19
- [21] Fütterer JJ, Briganti A, P De Visschere P, et al. Can clinically significant prostate cancer be detected with multiparametric magnetic resonance imaging? A systematic review of the literature. Eur Urol. 2015;68:1045-1053
- [22] Martorana E, Micali S, Ghaith A, Reggiani Bonetti L, Sighinolfi MC, Galli R, Paterlini M, Bianchi G. Advantages of single-puncture transperineal saturation biopsy of prostate: analysis of outcomes in 125 patients using our scheme. IntUrol-Nephrol. 2015 May;47(5):735-41. doi: 10.1007/s11255-015-0967-3. Epub 2015 Apr 8
- [23] Carignan A, Roussy JF, Lapointe V, Valiquette L, Sabbagh R, Pépin J. Increasing risk of infectiouscomplications after transrectal ultrasound-guided prostate biopsies: time to reassess antimicrobial prophylaxis? Eur Urol. 2012 Sep;62(3):453-9
- [24] Nam RK, Saskin R, Lee Y, Liu Y, Law C, Klotz LH, Loblaw DA, Trachtenberg J, Stanimirovic A, Simor AE, Seth A, Urbach DR, Narod A Increasing hospital admission rates for urological complications after transrectal ultrasound guided prostate biopsy. J Urol 2013 Jan; 189(1 Suppl):S12-7; discussion S17-8. doi: 10.1016/j.juro.2012.11.015.
- [25] Grummet JP1, Weerakoon M, Huang S, Lawrentschuk N, Frydenberg M, Moon DA, O'Reilly M, Murphy D. Sepsis and 'superbugs': should we favour the transperineal over the transrectal approach for prostate biopsy? BJU Int. 2014 Sep;114(3):384-8. doi: 10.1111/bju.12536. Epub 2014 Feb 19.

ESAOTE S.p.A Via Enrico Melen, 77 16152 Genova, ITALY, Tel. +39 010 6547 1, Fax +39 010 6547 275, info@esaote.com

Technology and features are system/configuration dependent. Specifications subject to change without notice. Information might refer to products or modalities not yet approved in all countries. Product images are for illustrative purposes only. For further details, please contact your Esaote sales representative.